

Introducing

Wispr[®] DIGITAL OTOSCOPE

by **WiscMed[®]**

SEE WHAT YOU'VE BEEN MISSING

Normal Left Ear	Foreign Objects	Acute Otitis Media	Structural Pathology
			 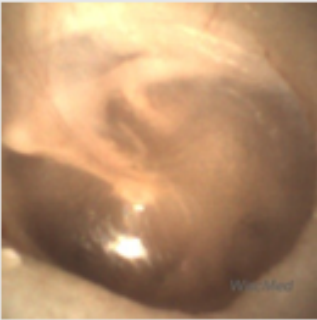 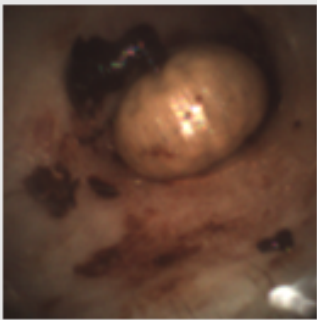 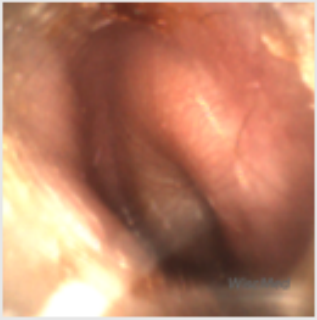 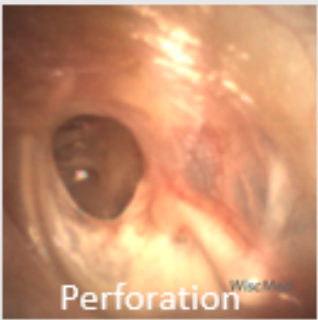 Perforation
			 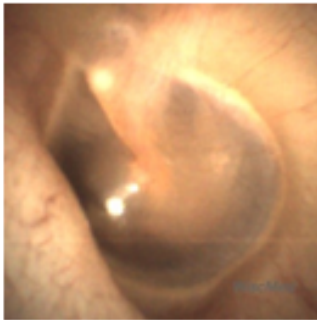  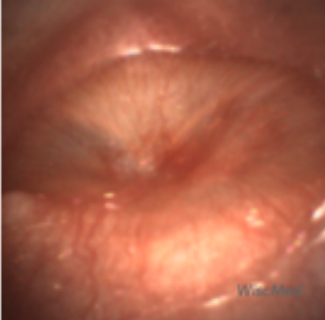 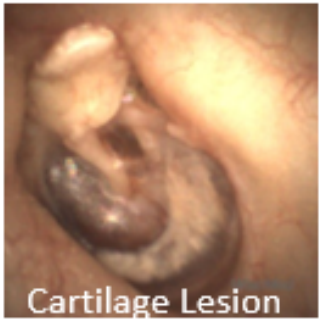 Cartilage Lesion
			 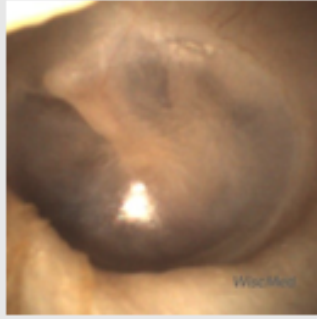 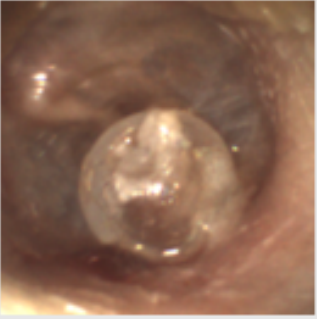 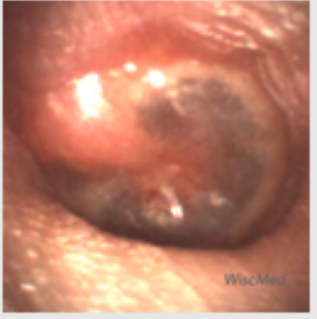 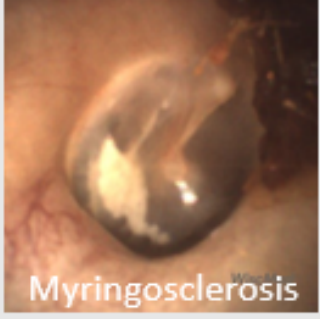 Myringosclerosis

